Original Article

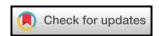

Effect of Beta vulgaris and Laurus Nobitis on Lipid Profile and Kidney in Hyperuricemia Rat

Khdhir, CJ¹, Raouf, CG², Shakor, JK^{3*}, Mohammed, SH³, Karim, DH⁴, Muhammd, SJ⁵, Salih, M⁶

- 1. College of nursing, University of Human Development, Sulaimani, KRG, Iraq
- 2. College of Health science, University of Human Development, Sulaimani, KGR, Iraq
- 3. Nursing Department, Darbandikhan Technical Institute, Sulaimani Polytechnic University, Sulaimani, KGR, Iraq
 4. Department of biology, college of science, University of Sulaimani, Sulaimani, KRG, Iraq
- 5. Department of animal science, college of agriculture engineering science, University of Sulaimani, Sulaimani, KRG, Iraq 6. Department of nursing, college of health and medical technology, Sulaimani Polytechnic University, Sulaimani, KGR, Iraq

How to cite this article: Khdhir CJ, Raouf CG, Shakor JK, Mohammed SH, Karim DH, Muhammd SJ, Salih M. Effect of Beta vulgaris and Laurus Nobitis on Lipid Profile and Kidney in Hyperuricemia Rat. Archives of Razi Institute. 2024;79(5):1005-1012. DOI: 10.32592/ARI.2024.79.5.1005



Copyright © 2023 by



Razi Vaccine & Serum Research Institute

ABSTRACT

Hyperuricemia is a major contributor to various chronic and metabolic diseases. It contributes to hyperlipidemia, elevated serum creatinine, hyperglycemia, and weight gain through multiple pathways and mechanisms. This study aimed to investigate the effects of Beta vulgaris and Laurus nobilis on reducing the risk of hyperuricemia-related metabolic disorders and kidney damage in a rat model. Twenty-four adult male albino rats (weighing approximately 200-220 g and aged 8-12 weeks) were housed in the animal facility. Hyperuricemia was induced in the model group by administering oxonic acid (250 mg/kg body weight). Treatment groups received either Beta vulgaris or Laurus nobilis following hyperuricemia induction. Kidney tissue samples were examined histopathologically, and biochemical tests were conducted on all rat groups. In rats treated with Laurus nobilis and Beta vulgaris, all biochemical parameters—excluding HDL—were significantly decreased compared to the hyperuricemia model rats ($P \le 0.01$). Notably, cholesterol (49.00±6.48), triglycerides (47.25±2.22), LDL (34.50±3.11), uric acid (4.90±0.22), urea (46.00±0.82), creatinine (0.35±0.03), blood glucose (193.00±11.20), and weight gain (77.75±2.06) were lower. Histopathological analysis showed reduced nephron damage in rats treated with Beta vulgaris and Laurus nobilis. This study demonstrated that hyperuricemia induces kidney damage and metabolic disorders, including dyslipidemia, hyperglycemia, increased serum creatinine, urea, and weight gain in model rats. Beta vulgaris and Laurus nobilis significantly reduced these biochemical parameters and ameliorated histopathological signs of hyperuricemia, such as glomerular atrophy and hydropic changes in proximal tubular epithelial cells. Laurus nobilis exerted a more substantial effect on lipid profile, blood glucose, serum creatinine, weight, and urea levels than Beta vulgaris.

Keywords: Hyperuricemia, Metabolic disorder, *Beta vulgaris*, Laurus nobilis, Kidney damage

Article Info:

Received: 21 January 2023 Accepted: 2 March 2023 Published: 31 October 2024

Corresponding Author's E-Mail: jamal.shakor@spu.edu.iq

1. Introduction

Hyperuricemia is recognized as a primary contributor to numerous chronic and metabolic diseases and is associated with a range of comorbidities. Studies show the prevalence of hyperuricemia in hospital patients is approximately 19.86% (1). Defined as an elevated serum uric acid level, hyperuricemia leads to uric acid accumulation in joints, resulting in gout. Additionally, high uric acid levels are implicated in cardiovascular disease, kidney damage, diabetes, and neurodegenerative diseases like Alzheimer's (2). This condition can also trigger metabolic disorders such dyslipidemia and impair glucose metabolism. Furthermore, hyperuricemia initiates systemic inflammation through mechanisms including glomerular damage, nephropathy, and vascular inflammation (2, 3, 4). Hyperuricemia is typically defined as a serum uric acid level exceeding 6.8 mg/dL in males, though this threshold can vary with age (5). This condition results from either excessive uric acid production due to metabolic dysfunction or decreased uric acid excretion due to renal impairment. Uric acid in the bloodstream is primarily derived endogenously through the breakdown of nucleic acids, specifically adenine and guanine, during cell death, and exogenously from the purine catabolism end products in the liver, muscles, intestines, and vascular endothelium (6). Uric acid is freely filtered through the glomeruli, with approximately 90% reabsorbed into capillaries in the proximal tubules (6). Around 70% of uric acid is excreted by the kidneys, while the remaining 30% is eliminated through the intestines (7). Hyperuricemia contributes to hyperlipidemia, elevated serum creatinine, hyperglycemia, and weight gain through various pathways and mechanisms (8). It has been observed that triglycerides (TG), total cholesterol (TC), and low-density lipoprotein (LDL) increase with rising uric acid levels, while high-density lipoprotein (HDL) decreases inversely with uric acid levels (4, 9, 10). Although the physiological mechanisms linking uric acid to these metabolic disorders are complex and involve multiple pathways and interactions (11), some pathophysiological mechanisms have been identified. For example, increased TG synthesis promotes uric acid production by accelerating the conversion of ribose-5phosphate to phosphoribosyl pyrophosphate (PRPP) via the NADP/NADPH metabolic pathway (11). Hyperuricemia can impair kidney function both directly, through uric acid accumulation, and indirectly, through mechanisms leading nephropathy. Additionally, hyperuricemia exerts detrimental effects on the kidneys, heart, and brain tissues, largely due to the oxidative stress induced by free radicals or reactive oxygen species generated by elevated uric acid levels (2). Beta vulgaris possesses antioxidant and antiinflammatory properties that have been leveraged in herbal medicine, including for reducing uric acid levels in rats (12, 13). Beta vulgaris L. can inhibit the xanthine oxidase enzyme, thereby preventing the conversion of xanthine to uric acid (14). Studies have also demonstrated its antihypercholesterolemic effects in rat models. Similarly, Laurus nobilis offers significant health benefits, notably in lipid profile regulation and antioxidant activity (15). Research has shown that Laurus nobilis can improve blood lipid profiles and potentially reduce the risk of cardiovascular disease (16). Additionally, its antioxidant effects may help mitigate kidney damage (17). This study aimed to evaluate the effects of Beta vulgaris L. and Laurus nobilis in reducing hyperuricemia-related risks, including dyslipidemia, hyperglycemia, weight gain, and kidney damage in a rat model.

2. Materials and Methods

2.1. Experimental (Laboratory) Animals

Twenty-four adult male albino rats (*Rattus norvegicus*) weighing approximately 200–220 g and aged 8–12 weeks were used in this study. The animals were housed in the animal facility under controlled conditions, with six rats per cage. The environment was maintained on a 12-hour light/dark cycle at a temperature of $22 \pm 4^{\circ}$ C, and the rats had ad libitum access to a standard pellet diet and tap water. The rats were divided into four groups, with six animals in each group. The hyperuricemia model group was administered oxonic acid to induce hyperuricemia. Following induction, two treatment groups were administered either *Beta vulgaris* or *Laurus nobilis* to assess therapeutic effects. The control group was neither exposed to hyperuricemia induction nor given treatment.

2.2. Preparation of *Beta Vulgaris*

Fruits were collected, shade-dried, and then ground into a fine powder using a mechanical grinder. The powder was stored in airtight containers. Beetroot extracts were prepared by soaking 1 gram of powder in 50 ml of 70% ethanol for 48–72 hours. The resulting solution was filtered and concentrated using a rotary evaporator. The concentrated extract was then lyophilized via freeze-drying to obtain a powder, which was stored in a dark container at 4°C until use.

2.3. Preparation of Laurus Nobilis

Five grams of dried bay leaf were boiled in 100 ml of distilled water. One ml of the bay leaf solution was administered to each rat daily by gavage, once per day, for two weeks.

2.4. Induction of Hyperuricemia

Hyperuricemia was experimentally induced in rats through intraperitoneal (IP) administration of oxonic acid at a dose of 250 mg/kg body weight, administered once daily for two weeks(18).

2.5. Biochemical examination and measurement 2.5.1. Collection of Blood Samples

At the end of the study, rats were fasted overnight and then anesthetized with an intraperitoneal injection of ketamine hydrochloride (50 mg/kg body weight) and xylazine (5 mg/kg body weight)(19). Blood samples were collected via cardiac puncture into gel tubes, then centrifuged at 3000 rpm for 15 minutes. The resulting serum was analyzed for biochemical parameters(20).

2.5.2. Estimation of Serum Biochemical

The following parameters were measured in serum using an automatic biochemistry analyzer (Cobas E 411, Roche, Germany)(21): serum uric acid (SUA), serum creatinine (SCr), urea, total cholesterol (TC), serum triglycerides (TG), high-density lipoprotein (HDL), low-density lipoprotein (LDL), and blood glucose (BG). The results are expressed in mg/dL.

2.5.3. Histopathological Examination

Histopathological tests were conducted to assess changes in renal tissue morphology and microscopic structure. Following collection, the renal cortex tissue was cleaned with 1% cold saline and preserved in 10% formalin. The samples were processed, embedded in paraffin blocks, and sectioned into 3 µm slices using a microtome. The fixed slices were stained with hematoxylin and eosin (H&E) and cover slips were affixed to the tissue slides using dibutyl phthalate polystyrene xylene (DPX). Examination was performed using a binocular microscope, and light micrographs of the fixed organs were captured.

2.5.4. Data Management

The biochemical data were analyzed using SPSS version 22. Mean and standard deviation were calculated for all biochemical tests. A one-way ANOVA test was employed to assess the statistical differences in mean biochemical parameters among the various rat groups. The results of the histopathological examinations are presented in figures and images.

3. Results

Table 1 illustrates the various biochemical parameters in the control, model, and treatment samples. Except for HDL, all biochemical parameters, including cholesterol, triglyceride, LDL, uric acid, urea, creatinine, blood sugar, and weight gain, were significantly decreased in the rat administered Laurus nobilis and Beta Vulgaris treatment compared to the hypouricemic model rat (P value ≤0.01). The mean in the hyperuricemia model rats were (49.00±6.48), (47.25±2.22), (34.50 ± 3.11) , (4.90 ± 0.22) , (46.00 ± 0.82) , (0.35 ± 0.03) , (193.00±11.20), and (77.75±2.06), respectively. Mean of cholesterol (35.25±2.99), triglyceride (27.50±3.00), HDL (10.25±0.68), and weight loss (-12.50±9.04) were even lower in the Laurus nobilis-treated rat compared to the control. While mean of LDL (21.13±2.10), uric acid (1.80 ± 0.22) , and creatinine (0.27 ± 0.05) were almost similar to the control, and mean urea (39.00±3.56) and blood sugar (162.75±6.75) were higher than the control. Almost cholesterol, triglyceride, LDL, uric acid, and body weight in Laurus nobilis-treated rat were significantly decreased compared to the Beta Vulgaris-treated rat.

4. Discussion

The aim of this study was to assess the physiological effects of *Beta vulgaris* L. and *Laurus nobilis* on the regulation of uric acid, urea, creatinine, dyslipidemia, hyperglycemia, weight gain, and kidney damage in a hyperuricemic rat model. The study found that inducing hyperuricemia with intraperitoneal administration of oxonic acid (250 mg/kg

body weight) resulted in a significant increase in uric acid levels, along with various metabolic disorders and kidney damage in the model rats. Elevated uric acid can induce dyslipidemia or hyperlipidemia, hyperglycemia, increased serum creatinine and urea levels, and weight gain through various complex mechanisms. Uric acid itself enhances the production of pro-inflammatory cytokines and gliosis in the hypothalamus, activating NF-kB, which contributes to dyslipidemia and glucose intolerance (22). Moreover, hyperuricemia may lead to kidney damage through multiple intricate pathways, including activation of the renin-angiotensin system (RAS), oxidative stress due to NADPH oxidase activation, mitochondrial dysfunction, epithelial-mesenchymal transition, endothelial dysfunction, and proliferation of vascular smooth muscle cells (23). The relationship between uric acid and kidney damage is complex, as elevated serum uric acid levels are associated with a pro-oxidative and pro-inflammatory state that can lead to kidney injury (2). Additionally, high uric acid levels significantly increased weight gain in the model rats. This finding is inconsistent with published literature that has demonstrated a positive correlation between body mass index (BMI) and uric acid, as adipose tissue in obese patients secretes more uric acid (24). Încreased body weight may be related to alterations in lipid profile and insulin resistance in the rat model. Furthermore, high body weight could also result from water retention and kidney failure in hyperuricemic rats. Beta vulgaris contains several bioactive compounds, including betalains and polyphenols, which exert metabolic effects and scavenge free radicals (25). Laurus nobilis is rich in components such as phenolic acids, flavonoids, and alkaloids (26). A recent study indicated that daily administration of 1 g of Beta vulgaris L. and 5 g of Laurus nobilis could significantly reduce uric acid levels and ameliorate the physiological complications associated with hyperuricemia in rats. This finding aligns with existing literature (27, 12, 16). In another study, administering 1.56 g/kg body weight per day of beet powder resulted in a decrease of 6.35 mg/dL in uric acid levels and a reduction of 4.35 nmol/mL in malondialdehyde (MDA), while 1.8 g/kg body weight per day of beet powder demonstrated a greater effect than allopurinol (12). The beneficial effects of Beta vulgaris may be attributed to its ability to inhibit xanthine oxidase, thereby reducing uric acid production from xanthine (14). This action of Beta vulgaris on hyperuricemia may also positively influence other metabolic adverse effects associated with the condition, such as dyslipidemia, hyperglycemia, elevated serum creatinine, and weight gain. In the current study, Laurus nobilis and Beta vulgaris significantly reduced total cholesterol, triglycerides, LDL, uric acid, urea, creatinine, blood sugar, and weight gain induced by hyperuricemia, bringing these parameters closer to control levels. Both Beta vulgaris and Laurus nobilis were effective in decreasing total cholesterol (TC), triglycerides (TG), LDL, and blood glucose, likely due to their anti-inflammatory and antioxidant properties (28, 15, 27).

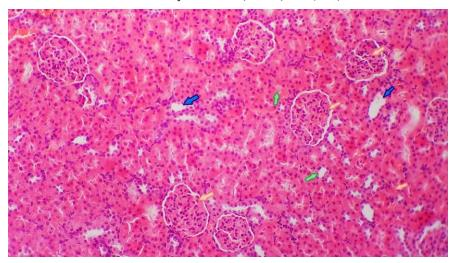

Figure 1. Shows the kidney of the control rat, where normal histological architecture of the kidney is seen, such as renal glomeruli (yellow arrow), proximal convoluted tubules (blue arrow), and distal convoluted tubules (green arrow), with H & E staining 10 X.

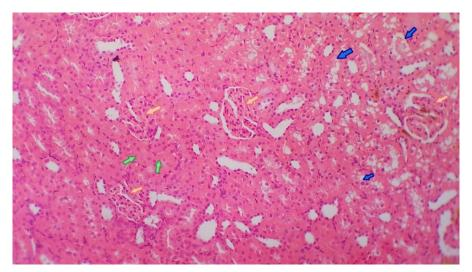

Figure 2. illustrates the kidney hyperuricemia model, with deterioration and atrophy of kidney glomeruli (yellow arrow). In proximal convoluted tubules, there are hydropic changes in the epithelial lining (blue arrow), whereas in distal convoluted tubules, there are no significant pathological changes (green arrow) H & E staining 10 X.

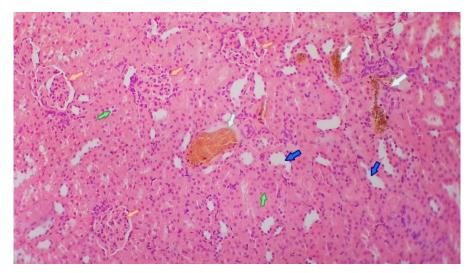

Figure 3. reveals that in the beetroot (*Beta Vulgaris*) model, there is degeneration of renal glomeruli indicated by narrowing or bowman space (yellow arrow), there are no significant pathological changes in proximal convoluted tubules (blue arrow) and distal convoluted tubules (green arrow), and throughout the section there is interstitial hemorrhage (white arrow). H & E staining 10 X.

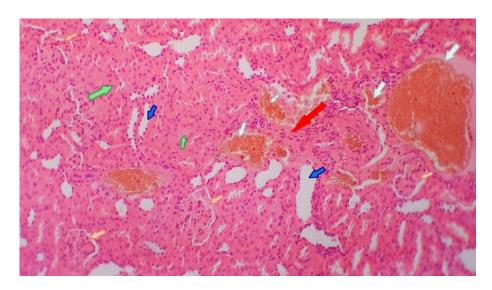

Figure 4. indicates kidney of Bay leaf model (Laurus nobilis), there is degeneration of renal glomeruli indicated by narrowing or bowman space (yellow arrow), there is no significant pathological changes in proximal convoluted tubules (blue arrow) and distal convoluted tubules (green arrow), throughout section there are interstitial hemorrhage (white arrow), and some area of fibrosis in renal tissue (red arrow) H & E staining 10 X.

Table 1. Mean and standard deviation of biochemical parameters in control, model and treatment rats

Groups	Control	Model	Laurus Nobilis	Beta vulgaris	Total	P. Value
	Mean ± SD	Mean ± SD	Mean ± SD	Mean ± SD	Mean ± SD	
Cholesterol (mg/dL)	37.00±4.32	49.00±6.48	35.25±2.99	41.00±5.60	40.56±7.08	0.01
Triglyceride (mg/dL)	35.50±5.57	47.25±2.22	27.50±3.00	34.50±2.38	36.19±7.99	0.000
HDL (mg/dL)	12.05±0.74	9.93±0.83	10.25±0.68	9.23±0.46	10.36±1.24	0.001
LDL (mg/dL)	21.75±2.06	34.50±3.11	21.13±2.10	27.00±1.41	26.09±5.89	0.000
Uric Acid (mg/dL)	1.10±0.08	4.90±0.22	1.80±0.22	2.25±0.29	2.51±1.50	0.000
Urea (mg/dL)	26.25±1.50	46.00±0.82	39.00±3.56	39.25±4.19	37.63±7.81	0.000
Creatinine (mg/dL)	0.24±0.03	0.35±0.03	0.27±0.05	0.28±0.04	0.28±0.05	0.015
Blood Sugar (mg/dL)	152.25±5.68	193.00±11.20	162.75±6.75	162.00±19.17	167.50±19.07	0.002
First Day Weight (gm)	210.00±8.16	205.00±5.77	235.00±19.15	210.00±8.16	215.00±15.92	0.013
Last Day Weith (gm)	259.50±15.86	282.75±4.57	222.50±23.70	256.50±15.29	255.31±26.58	0.002
Weight difference (gm)	49.50±10.25	77.75±2.06	-12.50±9.04	46.50±12.12	40.31±34.90	0.000

Beta vulgaris exhibits strong antioxidant activity, particularly in its ability to reduce malondialdehyde (MDA) levels in hypouricemic rats. Laurus nobilis has also demonstrated the capacity to reduce and scavenge free radicals such as DPPH, O2, and NO, as well as lipid peroxidation (12, 29, 26). Furthermore, Beta vulgaris possesses anti-inflammatory properties that can decrease levels of C-reactive protein (hs-CRP), intracellular adhesion molecule-1 (ICAM-1), vascular endothelial adhesion molecule-1 (VCAM-1), interleukin-6 (IL-6), E-selectin, and tumor necrosis factor-alpha (TNF- α) in rat models (27). However, a review study found no significant effect of Beta vulgaris on lipid profiles, including TC, TG, and LDL (30). Laurus nobilis exerts a greater physiological effect on lipid profile, blood glucose, serum creatinine, body weight, and urea levels compared to Beta vulgaris. In rats treated with Laurus nobilis, cholesterol, triglycerides, LDL, uric acid, urea, creatinine, and body weight were all significantly reduced compared to those treated with Beta vulgaris. The lower levels of urea and serum creatinine in the Laurus nobilis group indicate improved kidney function in this treatment cohort (31). This reduction in urea and serum creatinine levels may positively influence lipid and glucose metabolism while also mitigating kidney damage. The mean levels of cholesterol, triglycerides, HDL, and weight loss were lower in rats treated with Laurus nobilis compared to the control group, while the mean levels of LDL, uric acid, and creatinine were similar to those of the control group. In contrast, the mean levels of urea and blood sugar were elevated compared to the control. In the current study, the kidneys of hyperuricemic rats exhibited deterioration and atrophy of the glomeruli. The proximal convoluted tubules displayed hydropic changes in the epithelial lining, while the distal convoluted tubules did not show significant pathological changes. These findings align with existing literature indicating that hyperuricemia independently increases the risk of segmental glomerulosclerosis and tubular atrophy/interstitial fibrosis (32). Additionally, previous research has shown that kidney injury leads to increased interstitial fibrosis, macrophage infiltration, and autophagy due to various inflammatory processes, including the expression of NLRP3 and IL-1β, along with the activation of multiple cell-signaling pathways (3). Another study suggested that kidney damage in hyperuricemic rats is associated with uric acid-induced inflammatory activity, endothelial dysfunction, proliferation of vascular smooth muscle cells, and activation of the reninangiotensin system (7). The filtration of uric acid in the glomeruli and its reabsorption in the proximal tubules may contribute to the observed atrophy and pathological changes in these nephron segments. In this study, both Beta vulgaris and Laurus nobilis were found to ameliorate kidney deterioration; however, some degeneration in the renal glomeruli was noted, indicated by narrowing of the Bowman space and occasional interstitial hemorrhages. No significant pathological changes were observed in the proximal or distal convoluted tubules compared to the hyperuricemia model. In the Laurus nobilis group, some areas of fibrosis in renal tissue were noted. The differences in histopathological appearance between the two treatment groups may relate to the biochemical activities of Beta vulgaris and Laurus nobilis and could be influenced by the doses used in this study. Laurus nobilis has also been shown to protect against degeneration of tubular epithelium and glomeruli in diabetic-induced rat models (33). In this study, both blood creatinine and urea levels—biomarkers of kidney function—demonstrated better kidney function in the Laurus nobilis group compared to the Beta vulgaris group, as indicated by lower levels of these substances (31). This study found that elevated uric acid levels induce kidney damage and various metabolic disorders, including dyslipidemia, hyperglycemia, increased serum creatinine and urea, and weight gain in model rats. Specific doses of Laurus nobilis and Beta vulgaris significantly reduced total cholesterol (TC), triglycerides (TG), LDL, uric acid, urea, creatinine, blood sugar, and weight gain induced by hyperuricemia, often returning these levels to those observed in normal control rats. Laurus nobilis had a greater physiological impact on lipid profiles, blood glucose, serum creatinine, weight, and urea compared to Beta vulgaris. Both Laurus nobilis and Beta vulgaris ameliorated the histopathological effects of hyperuricemia, including glomerular atrophy and hydropic changes in the epithelial lining of the proximal convoluted tubules. Author contribution.

Acknowledgment

We would like to express our sincere gratitude to Biology Department at Sulaimani University for providing the necessary resources and facilities that made this research possible. We also wish to extend our thanks to our colleagues and fellow researchers in the department for their valuable insights, assistance with data collection.

Authors' Contribution

Study concept of the study has been developed by: C.JK. Acquisition and collecting of data was been arranged by:

Analysis and interpretation of data was managed: J.KS. Drafting of the manuscript has been prepared by: C.GR. Critical revision of the manuscript for important intellectual content were managed by: D.HK and S.JM. Statistical analysis was managed by: J.KS. Administrative and technical support were done by: M.AS.

Ethics

We hereby declare all ethical standards have been respected in preparation of the submitted article. This study has been approved by the ethical committee of Sulaimani Polytechnic University.

Conflict of Interest

The authors declare that they have no conflict of interest.

Grant Support

This study has been funded by the authors. It did not attain any financial support by any agencies.

Data Availability

This study has used the cleared raw data that have been collected from our laboratory (Biology Department at Sulaimani University). Data are available to use for further analysis.

References

- 1. Yang W, Ma Y, Hou Y, Wang Y GY C. Prevalence of Hyperuricemia and its Correlation with Serum Lipids and Blood Glucose in Physical Examination Population in 2015-2018: a Retrospective Study. Clin lab. 2019;1(65):8.
- 2. Gherghina M, Peride I, Tiglis M, Neagu TP, Niculae A, Checherita IA. Uric Acid and Oxidative Stress—Relationship with Cardiovascular , Metabolic , and Renal Impairment. 2022; 23(6), 3188
- 3. Wu M, Ma Y, Chen X, Liang N, Qu S, Chen H. Hyperuricemia causes kidney damage by promoting autophagy and NLRP3-mediated inflammation in rats with urate oxidase deficiency. 2021;1–9.
- 4. Suneja S, Kumawat R, Saxena R. Internet Journal of Medical Update Correlation between hyperuricemia and lipid profile in untreated dyslipidemic patients. 2018;13(1):3–9.
- 5. Maiuolo J, Oppedisano F, Gratteri S, Muscoli C, Mollace V. Regulation of uric acid metabolism and excretion. 2016;213:8–14.
- El R, Tallima H. Physiological functions and pathogenic potential of uric acid: A review. J Adv Res. 2017;8(5):487– 93.
- 7. Yanai H, Adachi H, Hakoshima M, Katsuyama H. Molecular Biological and Clinical Understanding of the Pathophysiology and Treatments of Hyperuricemia and Its Association with Metabolic Syndrome , Cardiovascular Diseases and Chronic Kidney Disease. 2021;22(17), 9221
- 8. Batchu U, Mandava K. Biochemical role of xanthine oxidoreductase and its natural inhibitors: an overview. 2016;8(10).
- 9. Ali N, Rahman S, Islam S, Haque T, Molla NH, Sumon AH, et al. The relationship between serum uric acid and lipid profile in Bangladeshi adults. 2019;(19)1–8.
- Peng T, Wang C, Kao T, Chan JY, Yang Y, Chang Y, et al. Relationship between Hyperuricemia and Lipid Profiles in US Adults. 2015(1), 127596
- 11. Kumar S, Banerjee A, Mahto M, Ranjan A. Evaluation of relationship between hyperuricemia and lipid profile. 2018;(June).4(6).
- 12. Wulandari A, Dirgahayu P, Wiboworini B. Antihyperurisemic Activity of Combination of Beetroot Powder (Beta vulgaris L) And Allopurinol in Potassium Oxonate-Induced White Rats. 2021;15(2):164–8.
- 13. Spiegel M, Gamian A, Sroka Z. Antiradical Activity of Beetroot (Beta vulgaris L.) Betalains. 2021;1–20.

- 14. Article O. In vitro study of red beetroot ethanol extract (Beta vulgaris L.) as xanthine oxidase inhibitor. 2021;12(1):414–9.
- 15. Review U, Universite CC, Orcid CA. Evaluation of Impact of Daily Laurus Nobilis Tea Consumption on the Lipid Profile and on the Increased Anti- Oxidant Activity In Healthy Volunteers. :1–16.
- 16. Chbili C, Maoua M, Selmi M, Mrad S, Khairi H, Limem K, et al. Evaluation of Daily Laurus nobilis Tea Consumption on Lipid Profile Biomarkers in Healthy Volunteers Evaluation of Daily Laurus nobilis Tea Consumption on Lipid Profile Biomarkers in Healthy Volunteers. J Am Coll Nutr. 2020;0(0):1–6.
- 17. Acqua SD, Cervellati R, Speroni E, Costa S, Uniti CS. Phytochemical Composition and Antioxidant Activity of Laurus nobilis L. Leaf Infusion. J Med food. 2009;12(4):869–76.
- 18. Khdhir C, Hussein RH, Azeez HA. Effect of Cherry Extract and Almond Oil on Oxonic cid-Induced Hyperuricemia in Male Albino Rats. 2019;22(4):59–67.
- 19. Irannejad A, Khatamsaaz S, Mokhtari MJ, Branch S, Branch K, Branch Z. Effect of Hydro-Alcoholic Extract of Rosemary on Lipid Profile and Liver Enzymes in Male Wistar Rats Fed with High-Fat Diet. 2022;may,1–21.
- 20. Abbasi M, Katadj JK, Cheraghi J, Zendehdel M. Antihyperglycemic and antihyperlipidemic effects of hydroalcoholic extract of Ferulago angulta in experimental hyperlipidemic rats. Iran J Vet Med. 2021;15(2):208–20.
- 21. Alp H, Aytekin I, Hatipoglu NK, Alp A, Ogun M. Effects of sulforophane and curcumin on oxidative stress created by acute malathion toxicity in rats. 2012 Jun 2;16.
- 22. Lu W, Xu Y, Shao X, Gao F, Li Y, Hu J, et al. Uric Acid Produces an Inflammatory Response through Activation of NF- κ B in the Hypothalamus: Implications for the Pathogenesis of Metabolic Disorders. Nat Publ Gr. 2015;(June):1–15.
- 23. Johnson RJ, Nakagawa T, Jalal D, Sánchez-lozada LG, Kang D, Ritz E. Full Reviews Uric acid and chronic kidney disease: which is chasing which? 2013;(March):2221–8.
- 24. Wang H, Wang L, Xie R, Dai W, Gao C, Huang X, et al. Association of Serum Uric Acid with Body Mass Index: A Cross- Sectional Study from Jiangsu Province, China. 2014;43(11):1503–9.
- 25. Bolea CA, Cantaragiu A, Andronoiu DG, Bahrim GE, Enachi E. Three Types of Beetroot Products Enriched with Lactic. 2020;9(6):786.
- 26. Kundakovic T, Kovacevic N, Simic M. Preliminary assay on the antioxidative activity of Laurus nobilis extracts. 2003;74(03):613–6.
- 27. Asgary S, Afshani M R, Sahebkar A, Keshvari M, Taheri M, Jahanian E, Rafieian-Kopaei M & NS. improvement of hypertension, endothelial function and systemic inflammation following short-term supplementation with red beet (Beta vulgaris L.) juice: a randomized crossover pilot study. J Hum Hypertens Vol. 2016;30:627–632.
- 28. Bourebaba N, Kornicka-garbowska K, Marycz K. Mitochondrion Laurus nobilis ethanolic extract attenuates hyperglycemia and hyperinsulinemia-induced insulin

- resistance in HepG2 cell line through the reduction of oxidative stress and improvement of mitochondrial biogenesis Possible implication in phar. Mitochondrion. 2021;59:190–213.
- 29. Kaurinovic B, Popovic M, Vlaisavljevic S. In Vitro and in Vivo Effects of Laurus nobilis L. Leaf Extracts. 2010;3378–90
- 30. Amirpoor A, Zavar R, Amerizadeh A, Asgary S, Moradi S, Farzaei MH, et al. Effect of Beetroot Consumption on Serum Lipid Profile: A Systematic Review and Meta-Analysis. Curr Probl Cardiol. 2022;47(7):100887.
- 31. Albasher G, Almeer R, Alarifi S, Alkhtani S, Farhood M, Al-otibi FO, et al. Nephroprotective Role of Beta vulgaris L. Root Extract against Chlorpyrifos-Induced Renal Injury in Rats. 2019(1):3595761.
- 32. Fan S, Zhang P, Wang AY, Wang X, Wang L, Li G, et al. Hyperuricemia and its related histopathological features on renal biopsy. 2019 Dec;20:1-8.
- 33. Rafaat R, Khalid A, Yener Z, Uyar A, Kawa A. Biomedical effects of Laurus nobilis L . leaf extract on vital organs in streptozotocin-induced diabetic rats: Experimental research. Ann Med Surg. 2021;61(November 2020):188–97.